# What is the best diagnosis?

- A. Mycosis fungoides
- B. Lymphomatoid papulosis
- C. Leukemia cutis
- D. Anaplastic large cell lymphoma
- E. Lichen planus

# Mycosis fungoides

CD4

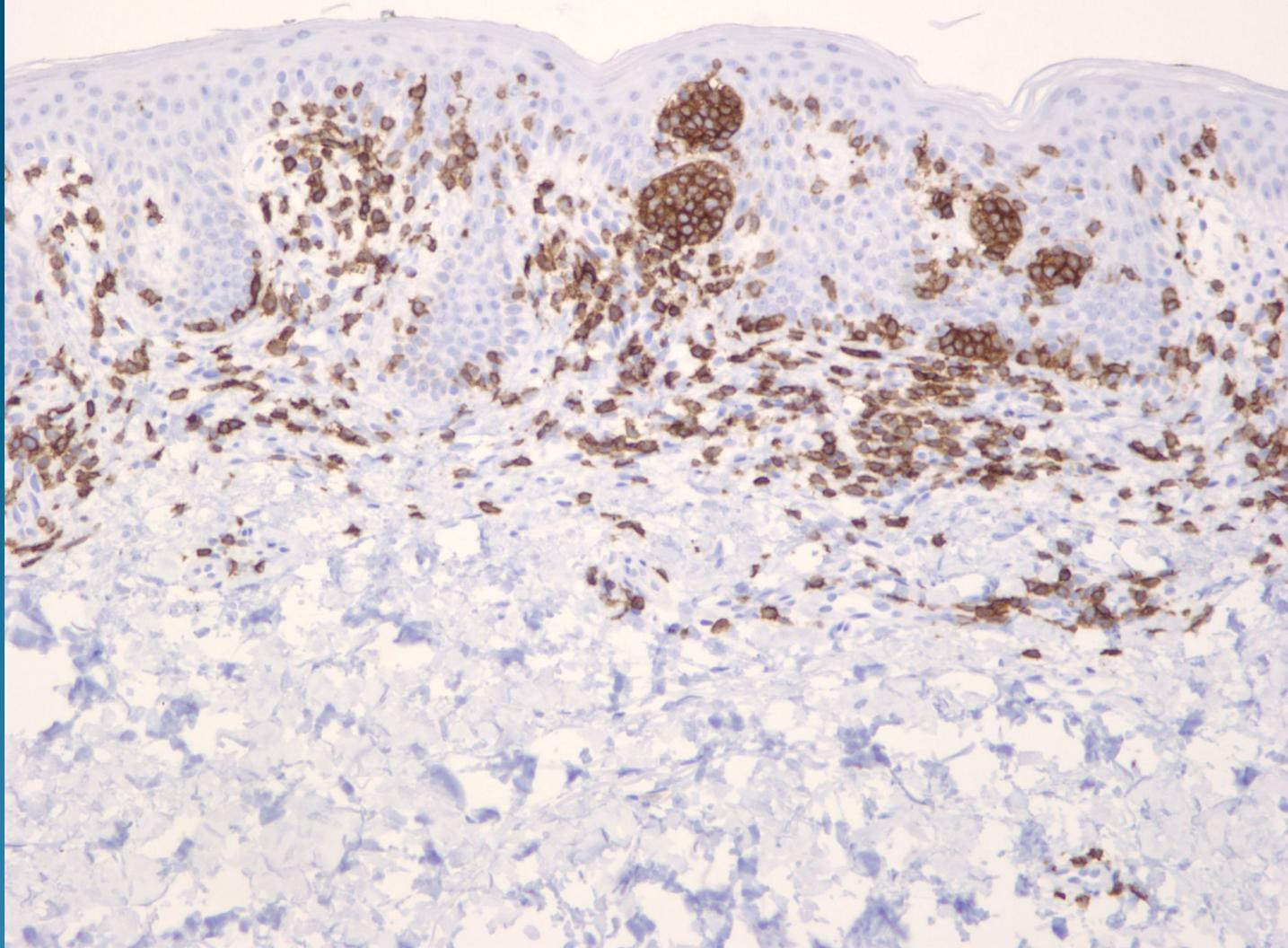

CD7



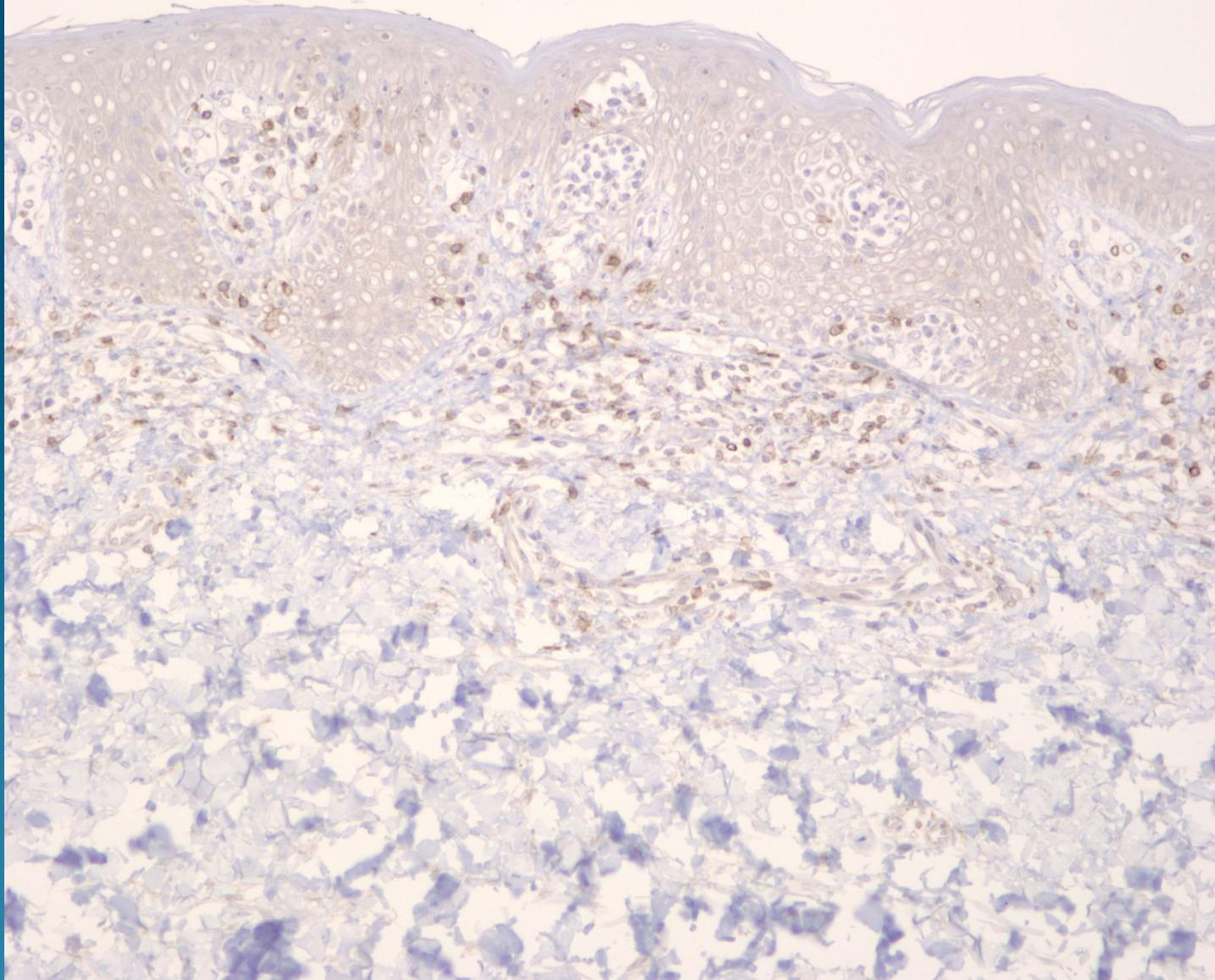

CD4 +  
with  
Loss of  
CD7 and  
CD5

Hyper-  
convolu-  
ted and  
hyper-  
chromatic  
lymphs



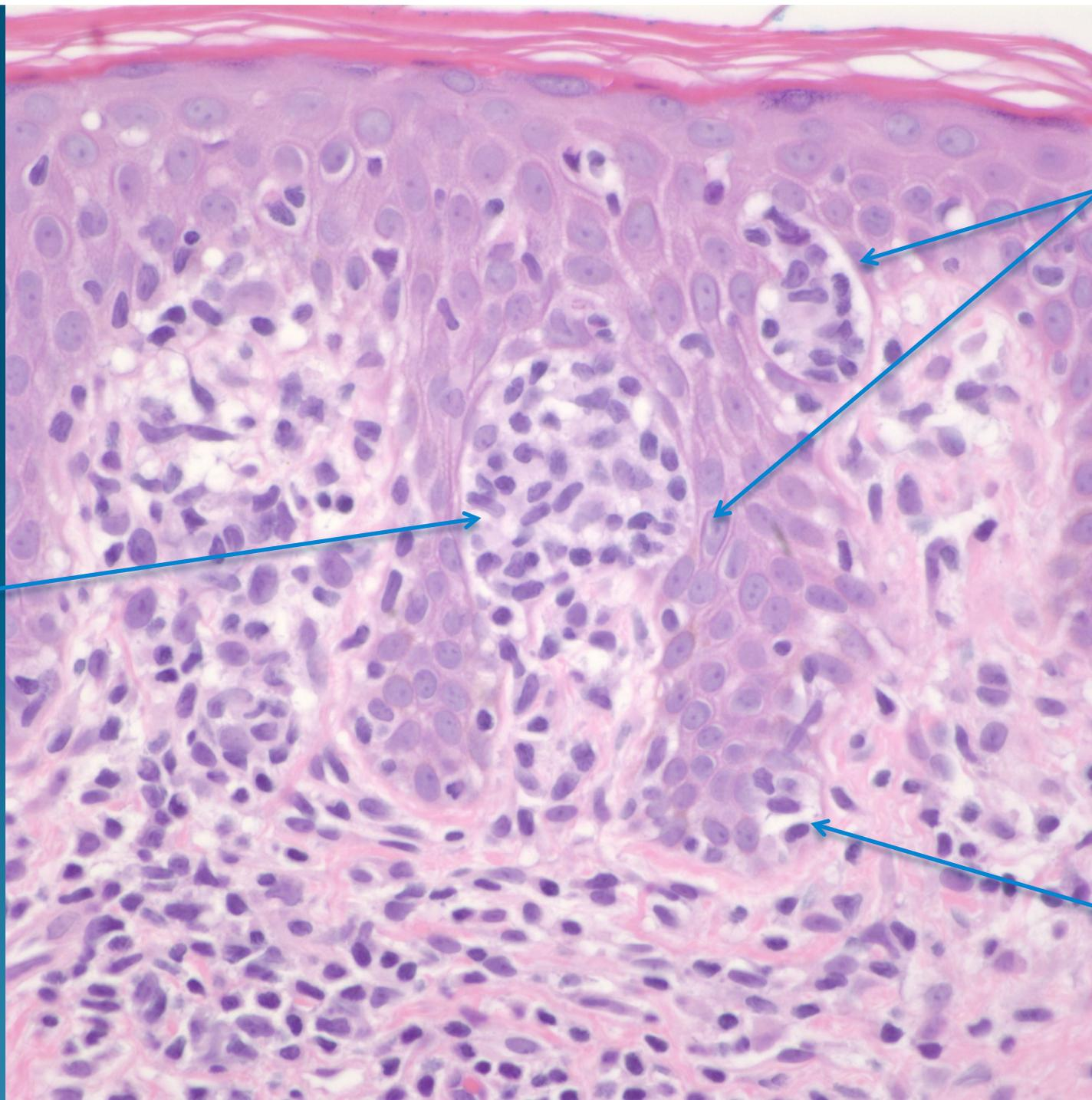

Pautrier  
Micro-  
abscess

Lymphs  
Intercalate  
with basal  
keratino-  
cytes